

A CASE OF PHEOCHROMOCYTOMA ARISING FROM HETEROTOPIC ADRENAL GLAND IN CHILDREN

BABUCI S. ¹, PETROVICI V. ^{1, 2}, NEGRU I. ¹, AMBROS I. ^{1, 2}, FEDORUC A. ², FOSA E. ¹

¹PMSI MCI, National Scientific-Practical Center of Pediatric Surgery "Natalia Gheorghiu"

²State University of Medicine and Pharmacy "Nicolae Testemitanu"

ABSTRACT

Pheochromocytoma is a rare tumor in children. We present the case of a 9-year-old female child with heterotopic retroperitoneal localized pheochromocytoma, clinically manifesting hypertension, tachycardia and headache. The diagnosis was based on abdominal ultrasound, CT and contrast-enhanced MRI, confirmed by evaluation of free plasma catecholamine metabolites and testing of fractionated urinary metanephrines.

This case is of interest due to an atypical position and vascularization of the pheochromocytoma, located retroperitoneally on the right, casuistically described in the literature, which created some diagnostic confusions.

The use of the trans peritoneal approach, in this case, allowed an excellent exposure and radical removal of the tumor without injuring the kidney and ureter attached to the tumor.

KEY-WORDS: Pheochromocytoma, heterotopy, hypertension, surgery, children

INTRODUCTION

Pheochromocytoma is a catecholamine-secreting neuroendocrine tumor that originates in the chromaffin cells of the adrenal medulla or extra-adrenal sites, both derived from the embryonic neural crest. The term "pheochromocytoma" is reserved for tumors involving the adrenal glands, while for extra-adrenal tumors that come from the sympathetic and parasympathetic ganglia and have a noradrenergic phenotype, the term "paraganglioma" is used. ^[1].

About 10-20% of these rare endocrine tumors manifest in childhood, often being associated with genetic mutations ^[2], the incidence being 0.2-0.5 cases per 1 million children. This neoplastic entity, producing catecholamines and their metabolites, represents 80-85% of catecholamine-secreting tumors, and about 80-90% of children being affected by hypertension at the time of diagnosis ^[3]. Most of these tumors are considered clinically benign, but about 10-15% of cases of pheochromocytomas and 20-50% of paragangliomas are potentially malignant forms ^[4]. However, both the "benign" and "malignant" forms of pheochromocytoma/paraganglioma are now appreciated to be potentially malignant forms, and a risk stratification approach is accepted to identify cases predisposed to metastatic spread in the future ^[5]. Pheochromocytoma may be associated with some cancer syndromes,

namely, multiple endocrine neoplasia type 2 (MEN2), von Hippel-Lindau disease, type 1 neurofibromatosis, etc. [6].

This study aims to elucidate the case of a 9-year-old patient with hypertension and tachycardia, diagnosed with pheochromocytoma located retroperitoneally in the anterior region of the lower renal pole with compression of the right renal hilum and upper ureter, the right adrenal gland not being imaginistically detected in the anatomical place.

Case presentation. The 9 years old girl, S.E., was hospitalized in our institution for a retroperitoneal tumor formation, presenting with general weakness, pronounced headache, periodic abdominal pain, periodic nausea, hypertension. According to my parents, I found out that the disease started 4 years ago with a headache, later the rest of the mentioned symptoms appeared.

At the time of hospitalization, the general condition of the patient was stable, the blood pressure in both arms being 180/130 mm / Hg, and the pulse rate of 125 beats per minute.

After initiating the treatment with captopril and nifedipine, blood pressure dropped to 154/110 mm / Hg for a period of time, but after - returning to initial values. The results of routine laboratory tests, ECG and chest X-ray did not show any pathological deviations.

Abdominal ultrasound showed a retroperitoneal tumor on the right. Abdominal computed tomography confirmed the presence of a retroperitoneal tumor on the right located between the antero-medial surface of the lower half of the right kidney and the duodenum, measuring 5.6 x 5.7 x 6.1 cm, which unevenly captures the contrast substance (fig. 1).

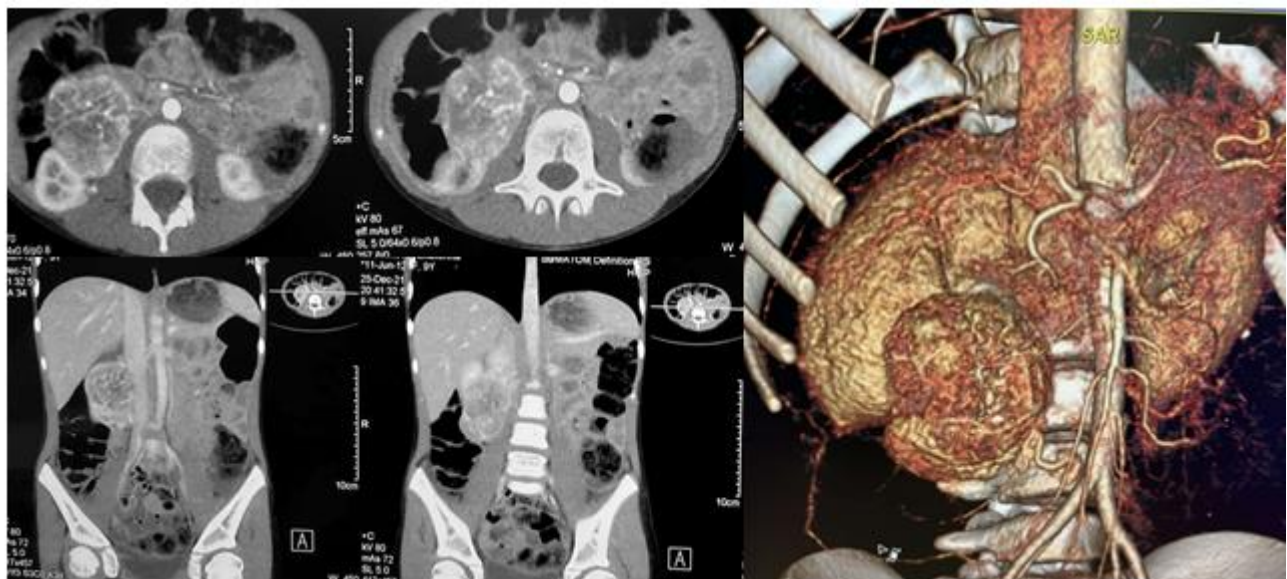

Fig. 1 (Patient S.E., 9 years. CT with intravenous contrast with iogexol performed preoperatively. Explanations in the text.)

Contrasting MRI of the abdomen revealed a heterogeneous volume formation, located anterior to the lower pole of the right kidney with clear capsular contour, with an intense inhomogeneous hypercontrastation predominantly peripheral, with central necrotic component, with compressive effect in the renal hilum, with no signs of renal structures and renal hilum invasion (Fig. 2).

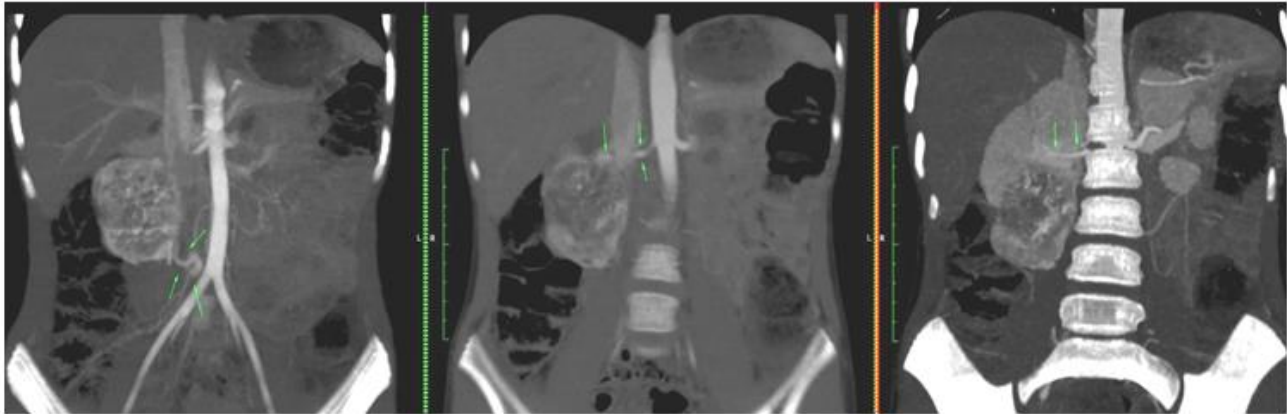

Fig. 2. (Patient S.E., 9 years. Contrast preoperative MRI: Heterotopic pheocarcinoma? Renal paraganglioma?)

The upper part of the formation is suspected to have a connection with a branch of the right renal artery, in the lower part - sinuous venous drainage with mesenteric vein. The adrenal gland on the right is not visible, the left - of normal size and structure. No signs of abdominal lymphadenopathy were found. Conclusion: ectopic pheochromocytoma? Renal paraganglioma?

Evaluation of free plasma catecholamine metabolites found increased levels of normetanephrine - 5217.9 pg / mL (norm: <196), methanephrine levels being within normal limits - 19.4 pg / mL (norm: <65). Testing of fractional urinary metanephrines revealed significantly increased values of normetanephrine - 5989.66 μ g / 24h (reference range for children aged 9-12 years: 55-422 μ g / 24h) and 3-methoxytyramine - 583.43 μ g / 24h (reference range: 192-228 μ g / 24h), while metanephrine values were within subnormal limits - <26.13 μ g / 24h (reference range: 43-188 μ g / 24h). At the same time, elevated serum aldosterone (41.6 ng / dL) and direct plasma renin (226.8 μ UI / mL) were found, while the aldosterone / renin index was 0.18 (norm: <3.7).

After preoperative preparation using doxazosin, transabdominal surgery was performed. Intraoperatively, a tumor formation of about 5-6 cm in diameter was found, well vascularized, with a macronodular surface, of hard-elastic consistency, with anterior location from lower surface of the kidney, which was compressing the renal hilum without invading the organ. After mobilization with ligation and sectioning of blood vessels, an intimate adhesion of the ureter to the tumor was observed, being of a smaller size compared to the ureteral segment localized above the tumor. The tumor was removed radically without damaging the capsule (Fig. 3). No other formations were found. The operation ended with the restoration of the anatomical plane.

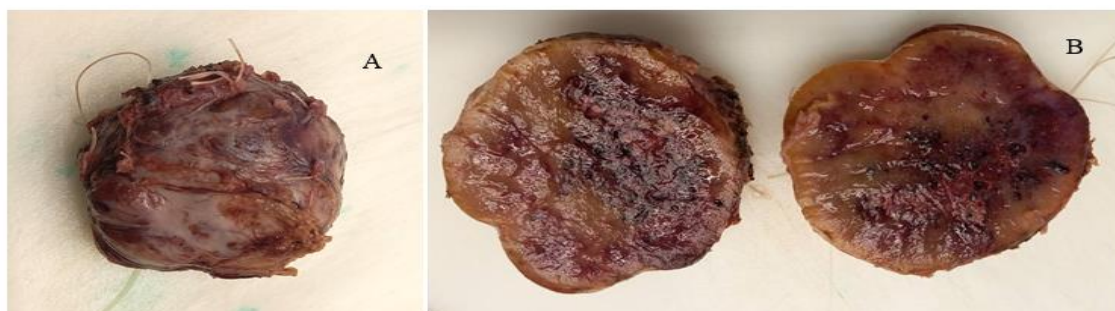

Fig. 3. (Macroscopic appearance of the removed tumor (A); B – the macroscopic sectioned appearance of the tumor, which has a yellowish-brown hue, at the subcapsular periphery a weakly differentiated yellowish area is determined; zonal, towards the center there is an accentuation of the vascular network, which contains thrombi; foci of necrosis and haemorrhage.)

We note that during the operation hypertension crises and hypotensive reactions caused by the secretion of catecholamines were present, but which were controllable.

Histological examination established the diagnosis of pleiomorphocellular pheochromocytoma with alveolar zonal pattern (Zellballen), with vascular and necrotic thrombohemorrhagic foci (fig. 4).

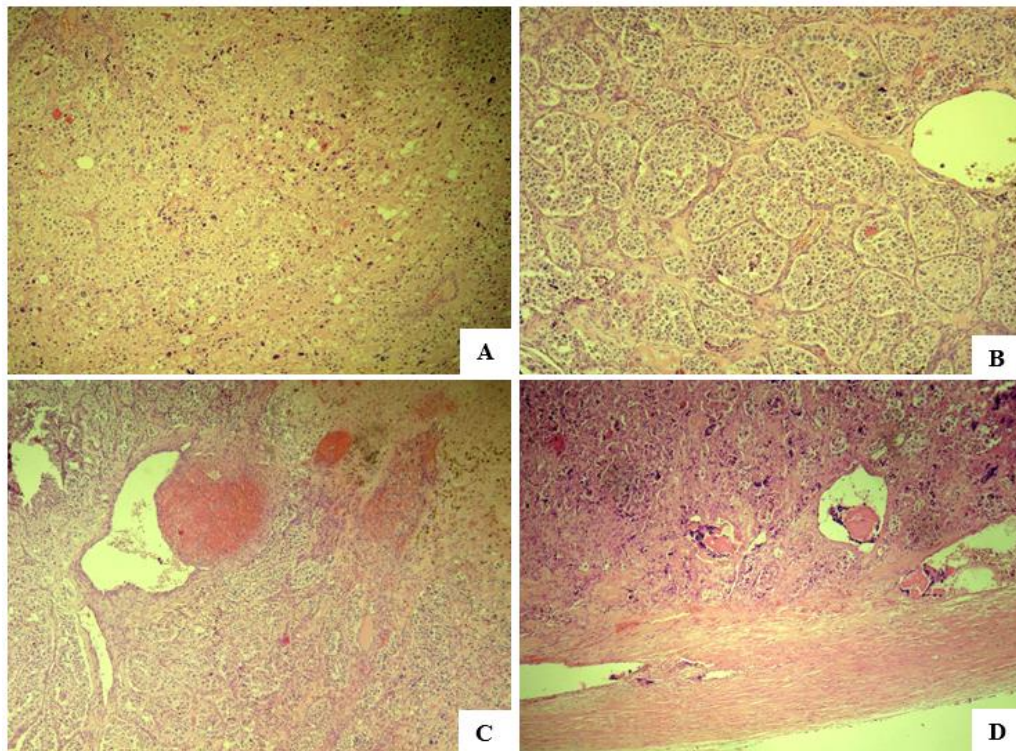

Fig. 4. (Microscopic aspect of ectopic adrenal neoplasm: A - Proliferation of chromophinic polygonal cells with nuclear polymorphism (irregular round nuclei, in various relation to bizarre pleomorphic nuclei with a more or less eosinophilic microgranular cytoplasm; B - Areas with uniform and non-uniform alveolar architecture characteristic to the Zellballen growth pattern; C - Parietal thrombosis in organization and revascularization (a) adjacent to an area of sclerosis with hemosiderosis and hemosiderophagy (b); D - Ectatic vessels in the peripheral area with protein-cell agglutinates with hyperchromic nuclei, some pleomorphic cells in the vessels from the capsule area.)

The results of the immunohistochemical test revealed a diffuse positive reaction of the cellular component to the marker Chromogranin-A and negative to Melan-A with a positive reaction in the sustentocyte cells at the periphery of the tumor nests which confirms histological features of pheochromocytoma with no definite invasion of the capsule or lymphovascular area (LV0). PASS score - adrenal gland pheochromocytoma; Scaled Score = 4.

The postoperative period evolved with episodes of transient hypotension, the blood pressure returning to normal values 3-4 days after surgery. The patient was discharged on the 10th day postoperatively with a blood pressure of 110/60 mm/Hg and a pulse rate of 103 beats per minute.

Discussions. The adrenal glands have a double embryological origin, the cortex coming from the mesoderm while the medullary layer - from the ectoderm, histopathologically differing in cell structure, organization and function [7]. Embryologically, the adrenal cortex is derived from the coelomic mesoderm of the urogenital crest during the 4th and 5th week of fetal development. Chromafin adrenal medulla is a component of the sympathetic nervous system. At the 7th-8th week of embryogenesis, the ectodermal cells of the neural crest separate from the celiac plexus and advance into the primordial cortex, thus developing the medullary layer of the adrenal gland. The aberrant or accessory adrenal glands are formed at the 7th and 8th week, with multiple or secondary primordia separated from the main gland. The adrenal cortex is completely differentiated in the three areas up to the age of 3 years [8].

Variations of the adrenal glands can be examined under four main criteria: absence, fusion ("Horseshoe" or "Butterfly"), and incorrect position of the adrenal glands and ectopic adrenal glands [9, 10, 11]. Ectopic adrenal tissue, first described by Morgagni (1740), is a rare entity associated with embryological developmental defects, with an incidence ranging from 1% -9.3%, although it can occur in 50% of new-borns regressing later in early childhood. Most ectopic adrenal tissue is found in the vicinity of the adrenal glands around the celiac axis. However, because the adrenal cortex and gonads originate from the urogenital crest, in the early periods of embryogenesis the adrenal cortical tissue may migrate with the gonadal descent. Usually, ectopic adrenal tissue is asymptomatic, being found incidentally during surgery in various regions of the body, including: retroperitoneal space, renal parenchyma, celiac plexus, intrathoracic, hepatic capsule, spermatic cord, testis and surrounding tissues, etc. Ectopic adrenal tissue requires a differential diagnosis of volume formations closely related to the urogenital system or on the path of gonadal descent [8, 12, 13].

Adrenal heterotopia is rare when accessory adrenal tissue is incorporated into adjacent organs due to incomplete separation of primitive adrenal cortical cells from the celomic mesothelium. Adrenal heterotopia can be complete or partial, depending on when both or only one part of the adrenal gland does not remain in the normal anatomical position [8]. In the literature are described cases of malposition of the adrenal gland with various variations of both arterial and venous vascularization [10].

Some reports have shown cases of functional adrenocortical adenoma or adrenocortical carcinoma originating from ectopic adrenal tissue, but cases of pheochromocytoma from ectopic adrenal tissue are casuistic [14]. Cases of retroperitoneal pheochromocytoma are also reported randomly [15].

The first case of pheochromocytoma was described by Felix Frankel in 1886 [16, 17]. According to some authors, the German pathologist Ludwig Pick (1912) proposed the term "pheochromocytoma", which comes from the Greek words "phaios" (dark), "chroma" (color) and "cytoma" (tumor) [18], others believe that this term was invented by Poll H. (1905) [19]. Max Schttelius (1849-1919) first described the histopathological features of the pheochromocytoma [20]. In 1926, Charles Mayo and Cesar Roux first reported successful surgical removal of pheochromocytoma [21].

Symptoms of pheochromocytoma are caused by increased levels of catecholamines (dopamine, norepinephrine, epinephrine, etc.) in the circulation, causing high blood pressure, tachycardia, changes in cardiac conduction, headache, sweating, face hyperemia, nausea, vomiting, dizziness. In some cases, hypertensive retinopathy or papillary edema may be found [22].

Although the basic investigation in the primary detection of adrenal gland tumors is imaging (computed tomography and MRI), the gold standard in the diagnosis of pheochromocytoma and paraganglioma is

the demonstration of excess catecholamine production [23,18]. Evaluation of methanephrines in plasma or urine are primordial because they have a higher diagnostic accuracy compared to catecholamine testing [24]. Depending on the biochemical phenotype, these tumors can be divided into 3 groups: noradrenergic tumors, which secrete mainly noradrenaline, adrenergic tumors which secrete mainly adrenaline, group 3 being composed of tumors in which predominantly dopamine is secreted [25]. The biochemical phenotype can be considered an indicator of tumor location. As an example, the secretion of adrenaline and metanephrine is usually characteristic of adrenal tumors, while extra-adrenal tumors secrete predominantly or exclusively noradrenaline and normetanephrine. Tumor production of 3-methoxytyramine is also associated with the extra-adrenal localization of the primary tumor [26, 27]. Some studies have found that the secretory phenotype of adrenal pheochromocytoma does not significantly influence the rate of hemodynamic complications during surgery, but may influence the postoperative outcome, noradrenergic tumors having worse outcomes than adrenergic ones, with higher rates of recurrence or malignant behaviour [28].

PET scanning technology uses several radiolabelled ligands, involved in the synthesis and metabolism of catecholamines and can be used to locate this type of tumor. 123I-methaiodobenzylguanidine scintigraphy, this substance being an analogy to norepinephrine with major affinity for the transport of norepinephrine, is useful to locate these tumors [18,29]. Simultaneous diagnosis of pheochromocytoma in both adrenal glands is called synchronous bilateral pheochromocytoma, while subsequent occurrence of pheochromocytoma in the contralateral adrenal gland after excision of unilateral pheochromocytoma is called metachronous bilateral pheochromocytoma [30].

Although the clinical manifestations of this tumor are quite clear, the correct diagnosis can often be confounded with adrenal neuroblastomas, about 20% of which have hypertension due to catecholamine release and compression of renal vessels. Another challenge is that some cases are normotensive, some authors reporting an incidence of about 12% of patients with pheochromocytoma. The non-secreting pheochromocytomas found in 4-13% of patients should be also considered. Therefore, adrenal tumors in children should be properly evaluated by a multidisciplinary team, and the exclusion of neuroblastoma is fundamental [31].

Composite pheochromocytoma is a very rare tumor of the adrenal medulla, which consists of neuroendocrine and neuronal components. Histologically, the endocrine portion is that of a pheochromocytoma, while the neuronal elements may represent neuroblastoma, ganglioneuroma, ganglioneuroblastoma, neuroendocrine carcinoma, or schwannoma. Although both pheochromocytomas and neurogenic tumors are derived from the neural crest, they are distinct entities. Symptoms can result from hypersecretion of hormones by any of the components [32].

Preoperative management of pheochromocytoma is aimed at controlling hypertension, heart rate and arrhythmia, evaluation and optimization of the myocardial function, restoration of circulating blood volume, electrolyte disorders removal and glucose levels normalization [33]. Preoperative preparation can take about 2-4 weeks and includes the use of α -adrenoceptor antagonists, which are the first-choice preparations (phenoxybenzamine, doxazosin).

Calcium channel blockers may be used in some cases to improve blood pressure control. The use of β -adrenoceptor antagonists is determined by the presence and severity of tachycardia, these preparations being indicated after an adequate blockade of α -adrenoceptors. The inhibitor of catecholamine synthesis, methyrosine, is used in combination with α -adrenoceptor antagonists in

patients with severe symptoms, such as those with biochemically active tumors or extensive metastatic tumors. It is recommended the treatment of these tumors to include, also, a high-sodium diet and an adequate fluid intake to restore the preoperative blood volume and prevent perioperative hypotension [34, 35, 36].

Surgical resection is the treatment of choice for patients with pheochromocytoma. Laparoscopic removal of pheochromocytoma is the preferred treatment, whereas in cases of a large tumor or difficult-to-approach paragangliomas, open laparotomy is recommended, depending on the location, and the surgeon's preference a trans peritoneal or retroperitoneal approach is performed [37, 38].

CONCLUSION

The described case is of interest due to an atypical position with a varied vascularization of the pheochromocytoma, located retroperitoneally on the right, described casuistically in the literature, which created some diagnostic confusions. The use of the trans peritoneal approach in this case allowed an excellent exposure and radical removal of the tumor without injury to the kidney and ureter attached to the tumor. Despite the ligation of the main vein of the tumor, during the surgical intervention, hypertensive ascents were found due to an abundant vascularization of the neoplasm without compromising the systemic hemodynamic. Preoperative use of selective postsynaptic $\alpha 1$ -adrenergic receptor blockers such as doxazosin in combination with calcium channel blockers (amlodipine) has provided a relatively adequate control of hypertension in children with heterotopic pheochromocytoma.

REFERENCE

1. Lenders J.W., Pacak K., Walther M.M., Linehan W.M., Mannelli M. et al. Biochemical diagnosis of pheochromocytoma: which test is best? *J. Am. Med. Assoc.* 2002. 287:1427-34.
2. Carrasquillo J.A., Chen C.C., Jha A., Ling A., Lin F.I., Pryma D.A., Pacak K. Imaging of pheochromocytoma and paraganglioma. *J. Nucl. Med.* 2021. 62:1033-42.
3. Whitelaw B.C., Prague J.K., Mustafa O.G., Schulte K.M., Hopkins P.A. et al. Pheochromocytoma crisis. *Clin. Endocrinol.* 2014. 80(1):13-22.
4. Gunawan V.L., Suarta K., Nilawati G.A.P., Arimbawa M., Darmajaya M. et al. Bilateral adrenal pheochromocytoma in a 14-year-old boy. *J. Pediatr. Surg. Case Rep.* 2019. 51:101318.
5. Juhlin C.C. Challenges in paragangliomas and pheochromocytomas: from histology to molecular immunohistochemistry. *Endocr. Pathol.* 2021. 32:228-44.
6. Pereira B.D., Da Silva T.N., Bernardo A.T., Cesar R., Luiz H.V., Pacak K., et al. A clinical roadmap to investigate the genetic basis of pediatric pheochromocytoma: which genes should physicians think about? *Int. J. Endocrinol.* 2018. 8470642:1-14.
7. Ross I.L., Louw G.J. Embryological and molecular development of the adrenal glands. *Clin. Anat.* 2015. 28(2):235-42.
8. Barwick T.D., Malhotra A., Webb J.A.W., Savage M.O., Reznick R.H. Embryology of the adrenal glands and its relevance to diagnostic imaging. *Clin. Radiol.* 2005. 60:953-9.
9. Vachharajani A., Bethin K., Mouillet J.F., Sadovsky Y., Saunders S. The rare occurrence of absent adrenals in a term infant: a case report and review of the literature. *Am. J. Perinatol.* 2006. 23:111-4.
10. Ozturk N.C., Usmansel D., Kara A., Ozturk H. Variation in the position, relation and vasculature of left suprarenal gland: a case report. *Surg. Radiol. Anat.* 2010. 32:985-8.

11. Ditzkoffsky N., Bradley N., Jeon P. Horseshoe adrenal gland: a rare congenital anomaly. *Surg. Radiol. Anat.* 2013. 35(8):749-54.
12. Zihni I., Karakose O., Yilmaz S., Ozcelik K.C., Pulat H., Demir D. Ectopic adrenal gland tissue in the inguinal hernia sac occurring in an adult. *Turk. J. Surg.* 2020. 36(3):321-3.
13. Senu S., Keser S.H., Gurbuz Y., Barisik N.O., Gul A.E. Clinicopathological evaluation of 15 ectopic adrenal tissues. *Arch. Iran Med.* 2021. 24(4):301-5. doi: 10.34172/aim.2021.42.
14. Ohsugi H., Takizawa N., Kinoshita H., Matsuda T. Pheochromocytoma arising from an ectopic adrenal tissue in multiple endocrine neoplasia type 2A. *Endocrinol. Diabetes Metab. Case Rep.* 2019. Oct 12. 2019:19-0073. Doi: 10.1530/EDM-19-0073.
15. Chaves C.E.R., Ayala D., Garcia G., Monroy D.C., Olarte J.C.S. Retroperitoneal pheochromocytoma: unusual presentation and atypical location. *Int. J. Surg. Case Rep.* 2021. 85:106248. doi: [10.1016/j.ijscr.2021.106248](https://doi.org/10.1016/j.ijscr.2021.106248).
16. Donckier J.E., Michel L. Pheochromocytoma: State-of-art. *Acta Chir. Belg.* 2020. 110:140-8.
17. Serras I., Baptista R.B., Francisco T., Casimiro A., Lito D. et al. Coexistence of pheochromocytoma and renal artery stenosis in a pediatric patient with hypertension. *Port. J. Nephrol. Hypert.* 2018. 32(1):78-82.
18. Tevosian S.G., Ghayee H.K. Pheochromocytomas and paragangliomas. *Endocrinol. Metab. Clin. N. Am.* 2019. 48:727-50.
19. Thompson L.D.R. Pheochromocytoma of the adrenal gland scaled score (PASS) to separate benign from malignant neoplasms. A clinicopathologic and immunophenotypic study of 100 cases. *Am. J. Surg. Pathol.* 2002. 26(5): 551-66.
20. Neumann H.P.H., Young W.F., Eng Ch. Pheochromocytoma and paraganglioma. *N. Engl. J. Med.* 2019. 381:552-65.
21. Welbourn R.B. Early surgical history of phaeochromocytoma. *Br. J. Surg.* 1987. 74:594-6.
22. Zerhouni H., Kaddouri N., Abdelhak M., Benhmamouch N., Barahoui M. Le phéochromocytome de l'enfant. À propos de deux cas. *Ann. Urol.* 2002. 36:87-94.
23. Sarathi V., Pandit R., Patil V.K., Lia A.R., Bandqar T.R., Shah N.S. Performance of plasma fractionated free metanephrines by enzyme immunoassay in the diagnosis of pheochromocytoma and paraganglioma in children. *Endocr. Pract.* 2012. 18(5):694-9.
24. Lenders J.W., Eisenhofer G. Update on modern management of pheochromocytoma and paraganglioma. *Endocrinol. Metab.* 2017. 32:152-61.
25. Eisenhofer G., Lenders J.W., Goldstein D.S., Mannelli M., Csako G. et al. Pheochromocytoma catecholamine phenotypes and prediction of tumor size and locatioby use of plasma free metanephrines. *Clinical Chemistry.* 2005. 51:735-44.
26. Funahashi H., Imai T., Tanaka Y., Tobinaga J., Wada M. et al. Discrepancy between PNMT presence and relative lack of adrenaline production in extra-adrenal pheochromocytoma. *J. Surg. Oncol.* 1994. 57:196-200.
27. van Berkel A., Lenders J.W.M., Timmers H.J.L.M. Biochemical diagnosis of phaeochromocytoma and paraganglioma. *Eur. J. Endocrinol.* 2014. 170:R109-R119.
28. Furnica R.M., Dusoruth M.M., Persu A., Gruson D., Mourad M., Maiter D. Influence of secretory phenotype and preoperative preparation on surgical outcome in pheochromocytoma. *Endocr. Connect.* 2021. 10(1):92-101.
29. Park H., Kim M.S., Lee J., Kim J.H., Jeong B.C. et al. Clinical presentation and treatment outcomes of children and adolescents with pheochromocytoma and paraganglioma in a single center in Korea. *Front. Endocrinol.* 2021. 11:610746. doi: 10.3389/fendo.2020.610746.
30. Sarathi V. Characteristics of pediatric pheochromocytoma/paraganglioma. *Indian J. Endocr. Metab.* 2017. 21:470-4.

31. Younes A., Elgendy A., Zekri W., Fadel S., Elfandy H. et al. Operative management and outcomes in children with pheochromocytoma. *Asian J. Surg.* 2022. 45:419-24.
32. Steen O., Fernando J., Ramsay J., Prebtani A.P.H. An unusual case of a composite pheochromocytoma with neuroblastoma. *J. Endocrinol. Metab.* 2014. 4(1-2):39-46.
33. Strauss L. A practical approach to children with phaeochromocytomas and paragangliomas. *South. Afr. J. Anaesth. Analg.* 2018. 24(3):S43-S48.
34. Romero M., Kapur G., Baracco R., Valentini R.P., Mattoo T.K., Jain A. Treatment of hypertension in children with catecholamine-secreting tumors: a systemic approach.
35. Fang F., Ding L., He Q., Liu M. Preoperative management of pheochromocytoma and paraganglioma. *Front. Endocrinol.* 2020. 11:586795. doi: 10.3389/fendo.2020.586795.
36. Seamon M.L., Yamaguchi I. Hypertension in pheochromocytoma and paraganglioma: evaluation and management in pediatric patients. *Curr. Hypertension Rep.* 2021. 23:32. <https://doi.org/10.1007/s11906-021-01150-9>.
37. Jain A., Baracco R., Kapur G. Pheochromocytoma and paraganglioma-an update on diagnosis, evaluation, and management. *Pediatr. Nephrol.* 2020. 35(4):581-94.
38. Ban E.J., Yap Z., Kandil E., Lee C.R., Kang S.W. et al. Hemodynamic stability during adrenalectomy for pheochromocytoma: A case control study of posterior retroperitoneal versus lateral transperitoneal approaches. *Medicine.* 2020. 99:7(e19104).